Stefan Seidl (Autor)

Atlas of Colposcopy for Practice and Teaching

E-learning and E-teaching with mono- and stereoscopic teaching series

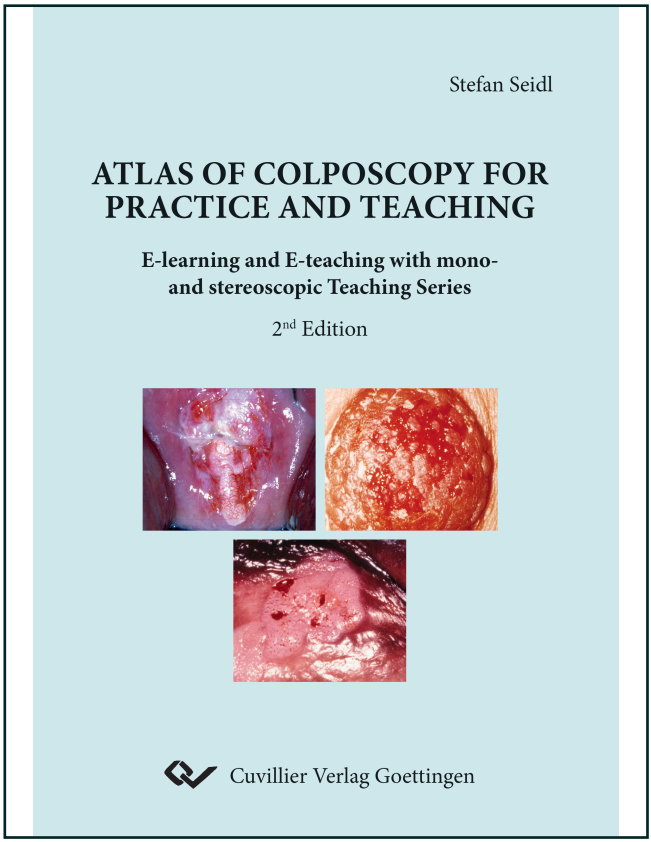

https://cuvillier.de/de/shop/publications/8057

Copyright:
Cuvillier Verlag, Inhaberin Annette Jentzsch-Cuvillier, Nonnenstieg 8, 37075 Göttingen, Germany
Telefon: +49 (0)551 54724-0, E-Mail: info@cuvillier.de, Website: https://cuvillier.de

CONTENTS

Preface 11

Development of colposcopy and colpo-photography 13
What is colposcopy? 19
Colposcopic nomenclature and classification over the years 21

PORTIO-CERVIX 21
Elementary colposcopy/ basic colposcopy 25
Normal colposcopic findings at the portio cervix 25

MONOSCOPIC TEACHING SERIES 27
STEREOSCOPIC TEACHING SERIES 35

Advanced colposcopy 47
Abnormal findings at the portio 47
Differential colposcopy – dysplasia practice /center 47
Differential colposcopy 47

Part 1: The mosaic *49*
Part 2a: The vessels – vascularisation *59*
Part 2b: The vessels – punctation *67*
Part 3: Acetic-white epithelium/atypical transformation zone *73*
Part 4: Leukoplakia *82*
Part 5: Erosion – ulcer *90*

TEACHING SERIES ABNORMAL FINDINGS, MONOSCOPIC 99
TEACHING SERIES ABNORMAL FINDINGS STEREOSCOPIC 113

Miscellaneous Findings 131
TEACHING SERIES MISCELLANEOUS FINDINGS MONOSCOPIC 131
TEACHING SERIES MISCELLANEOUS FINDINGS STEREOSCOPIC 145

The colposcopically targeted biopsy – target biopsy 162
TEACHING SERIES TARGETED BIOPSY 165

VAGINA 173
TEACHING SERIES VAGINA, MONOSCOPIC 173
TEACHING SERIES VAGINA, STEREOSCOPIC 185

Dieses Werk ist copyrightgeschützt und darf in keiner Form vervielfältigt werden noch an Dritte weitergegeben werden.
Es gilt nur für den persönlichen Gebrauch.

VULVA – VULVOSCOPY 199

Differential vulvoscopy

Part 1: Diagnostic help through colposcopy and colour tests *201*
Part 2: Lichen sclerosus vulvae and vulvoscopy *209*
Part 3: Intra-epithelial neoplasiae of the vulva a. White lesions – leukoplakia *216*
Part 4: Intra-epithelial neoplasiae of the vulva b. Reddish lesions – erythroplakia *224*
Part 5: Intra-epithelial neoplasiae of the vulva. Brownish-dark lesions *230*

TEACHING SERIES VULVOSCOPY, MONOSCOPIC 237

TEACHING SERIES VULVOSCOPY, STEREOSCOPIC 251

Outpatient treatment 275

TEACHIMG SERIES OUTPATIENT TREATMENT 277

MAMILLA – MAMILLOSCOPY 295

TEACHING SERIES MAMILLOSCOPY, MONOSCOPIC 297

TEACHING SERIES MAMILLOSCOPY, STEREOSCOPIC 311

FUNCTIONAL COLPOSCOPY 322

TEACHING SERIES FUNCTIONAL COLPOSCOPY 325

DYSHYGRASIA 334

TEACHING SERIES DYSHYGRASIA 335

SPECIAL COLPOSCOPIC FINDINGS 339

TEACHING SERIES SPECIAL COLPOSCOPIC FINDINGS 339

COLPOSCOPIC PROCESS CONTROL OF FINDINGS 343

TEACHING SERIES COLPOSCOPIC OBSERVATIONS OF DEVELOPMENT 343
of findings, short-, medium-, long-term

Subject Index 355

Bibliography 361

Expressions of acknowledgements 365

Technical information for the viewing of teaching series 366

Dieses Werk ist copyrightgeschützt und darf in keiner Form vervielfältigt werden noch an Dritte weitergegeben werden.
Es gilt nur für den persönlichen Gebrauch.